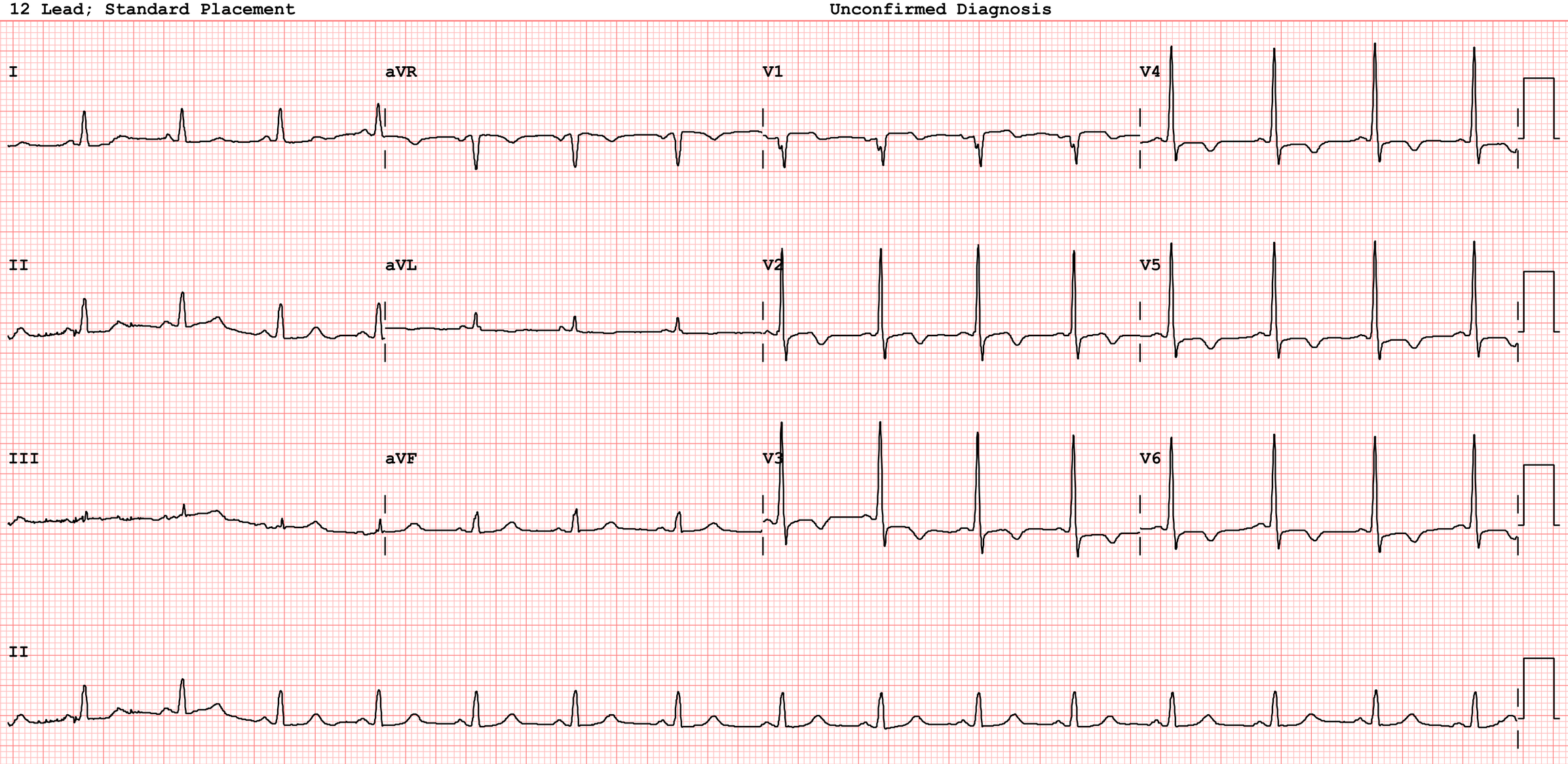
POREEKA MAMJIU 07/05/2021 19:19:02

85 Years Male SRINIVASA HEART CENTRE,HNK,WGL.

Rate	91	. SINUS RHYTHM	normal P axis, V-rate 50- 99
RR	659	. BORDERLINE SHORT PR INTERVAL	PR int <120mS
PR	111	. NONSPECIFIC INTRAVENTRICULAR CONDUCTION DELAY	QRSd >115mS, not LBBB/RBBB
QRSD	121	. NONSPECIFIC T ABNRM, ANTEROLATERAL LEADS	T <-0.10mV, I aVL V2-V6
QT	358		
QTcB	441		
QTcF	411		
--AXIS--			
P	35		
QRS	42		
T	75		

- ABNORMAL ECG -

12 Lead; Standard Placement Unconfirmed Diagnosis



Device: Speed: 25 mm/sec Limb: 10 mm/mV Chest: 10.0 mm/mV F 60~ 0.15-150 Hz 100B CL P?